korona



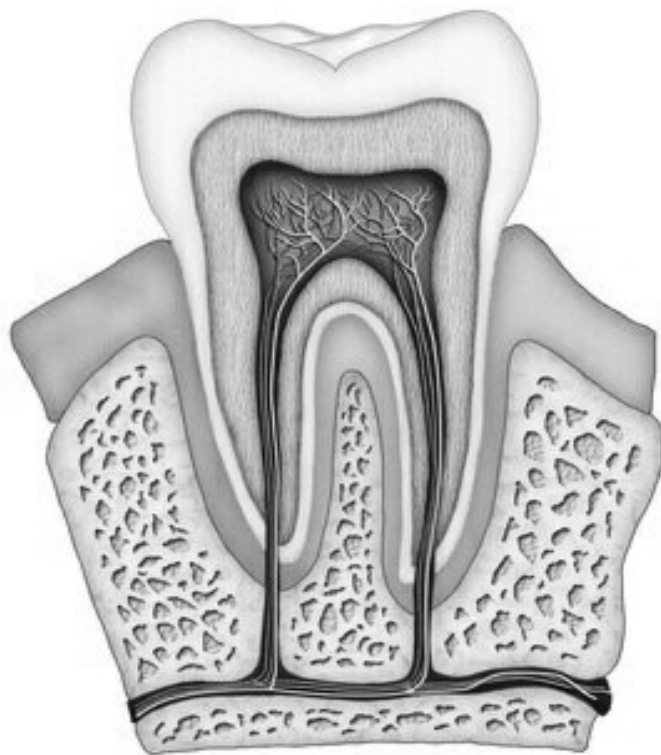

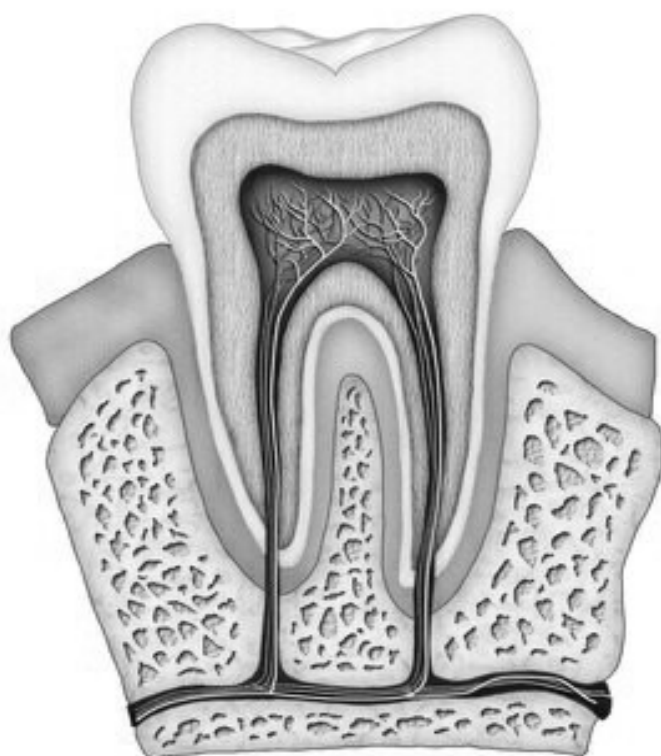

szyjka



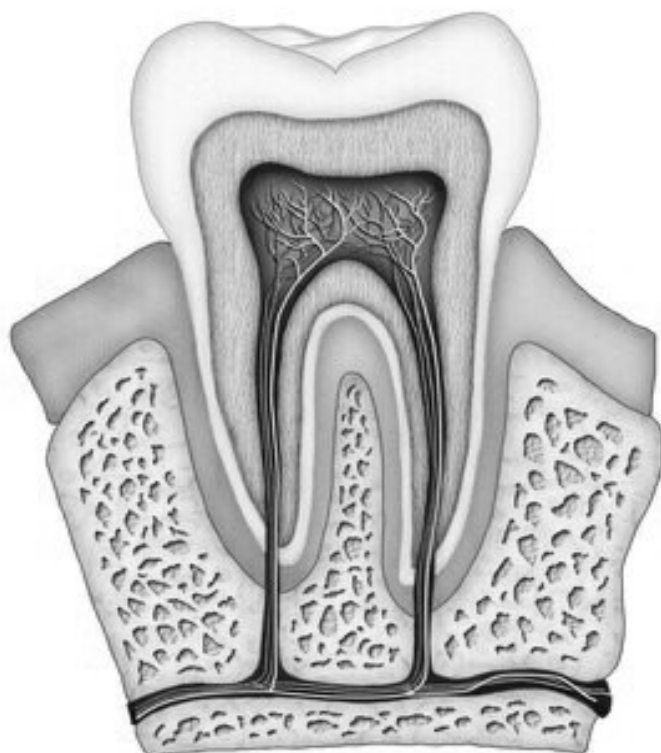

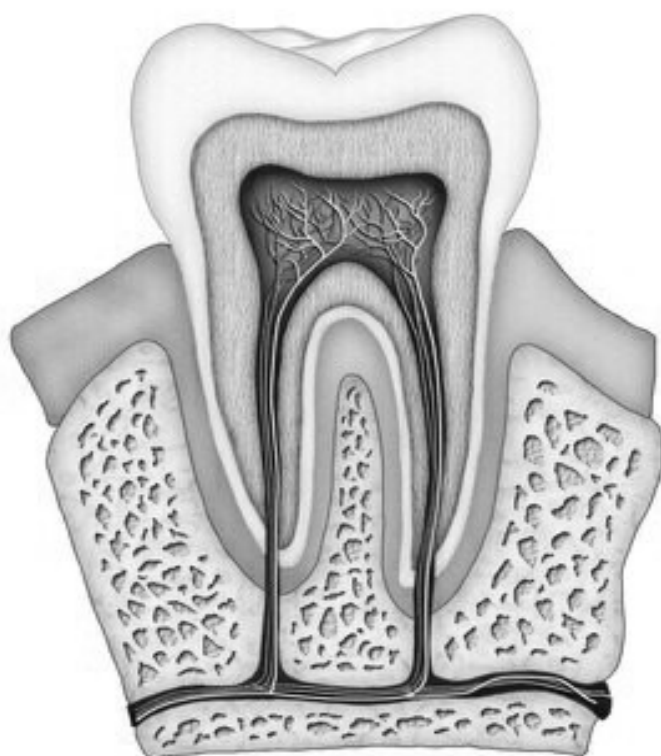

korzeń



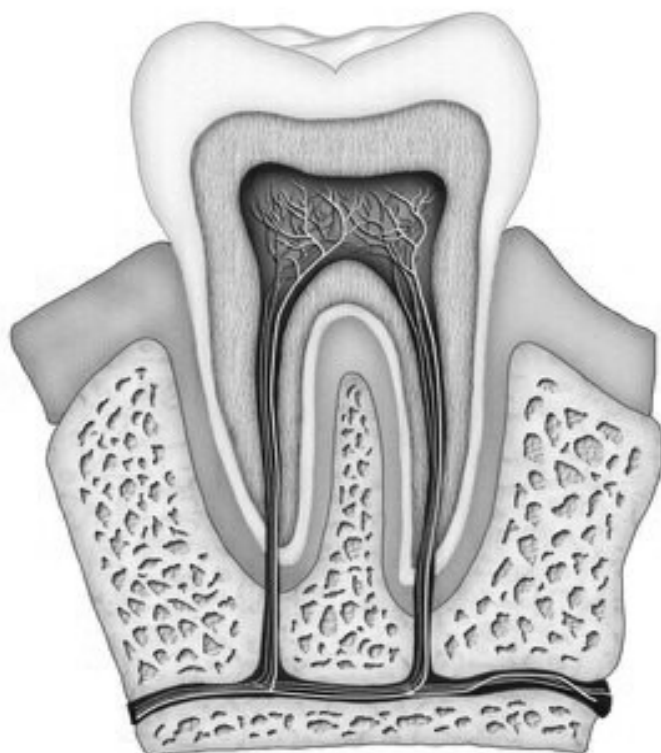

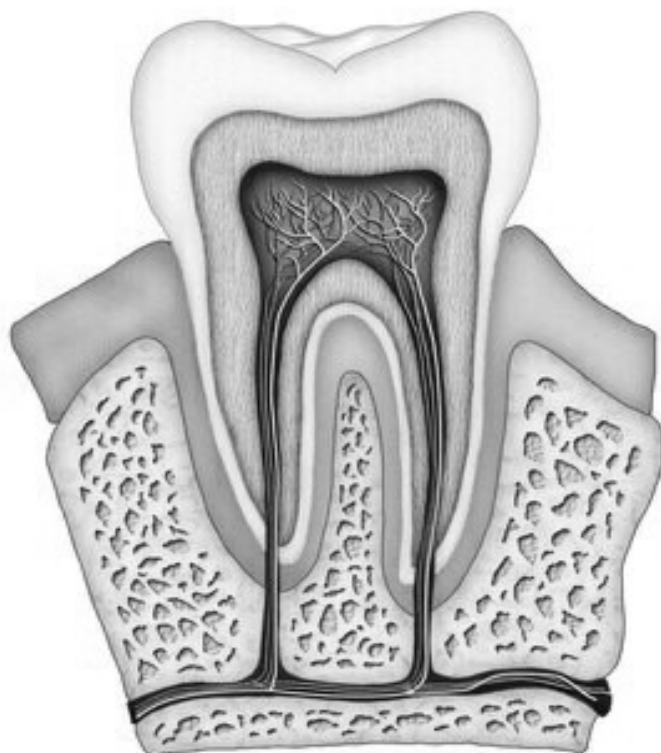

szkliwo



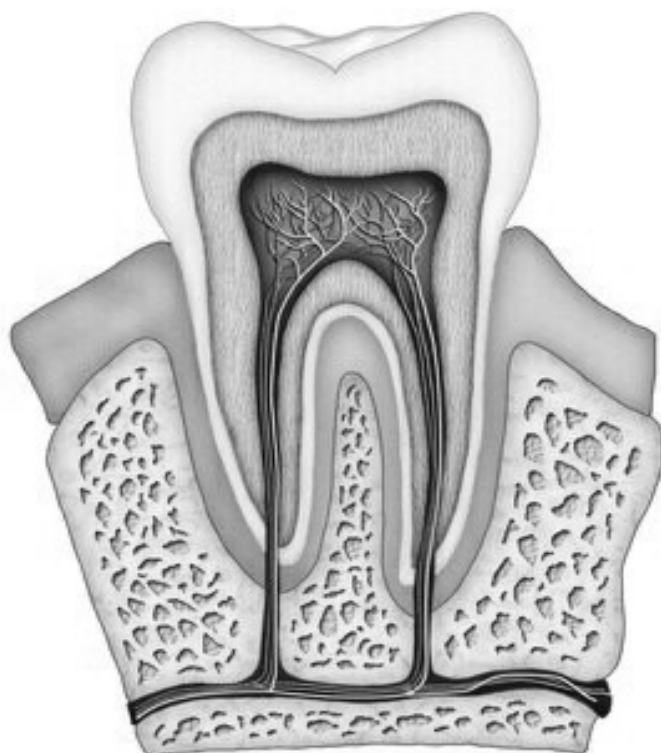

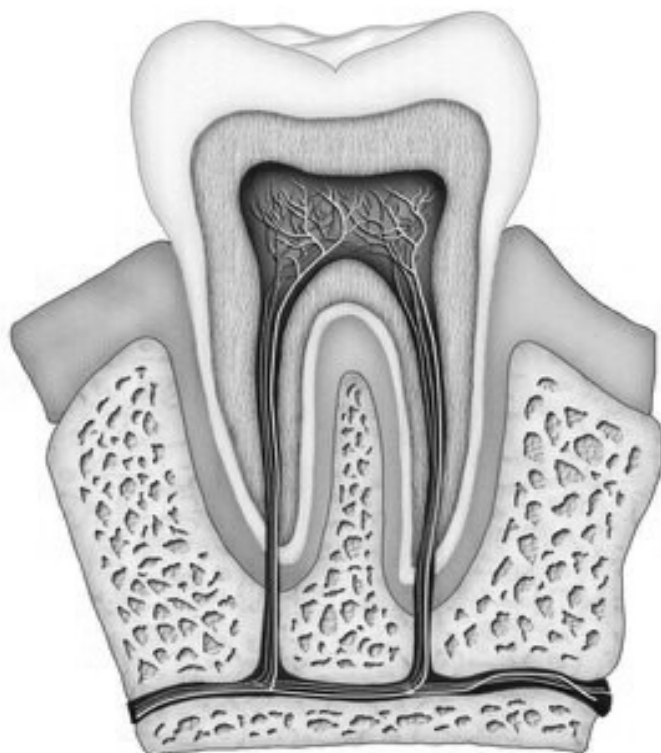

zębina



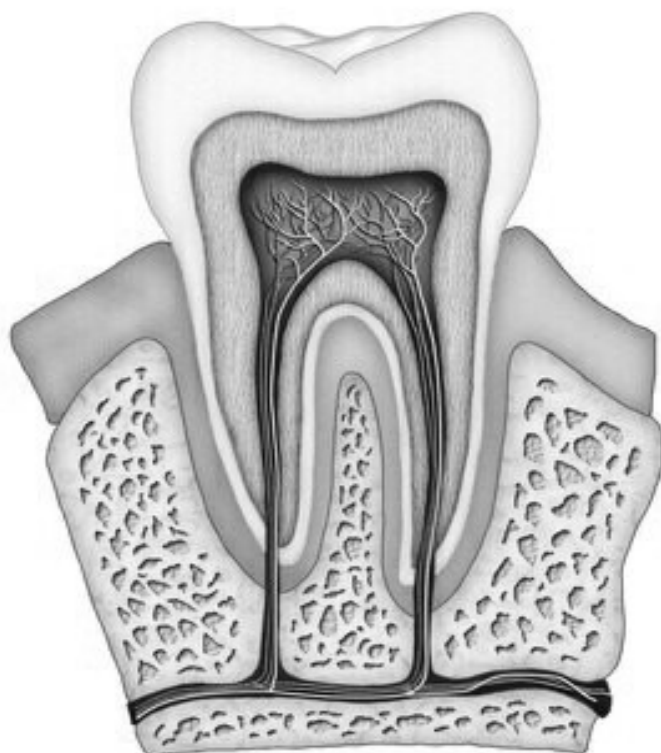

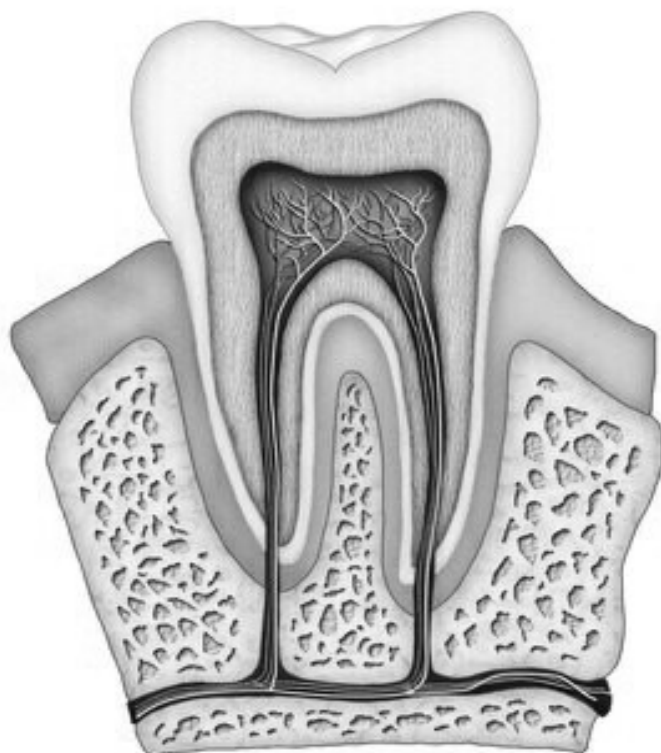

miazga



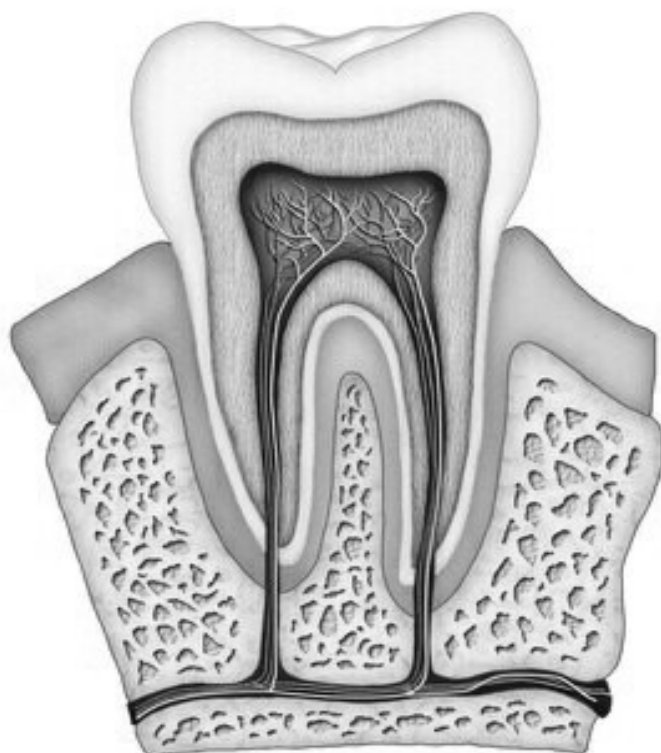

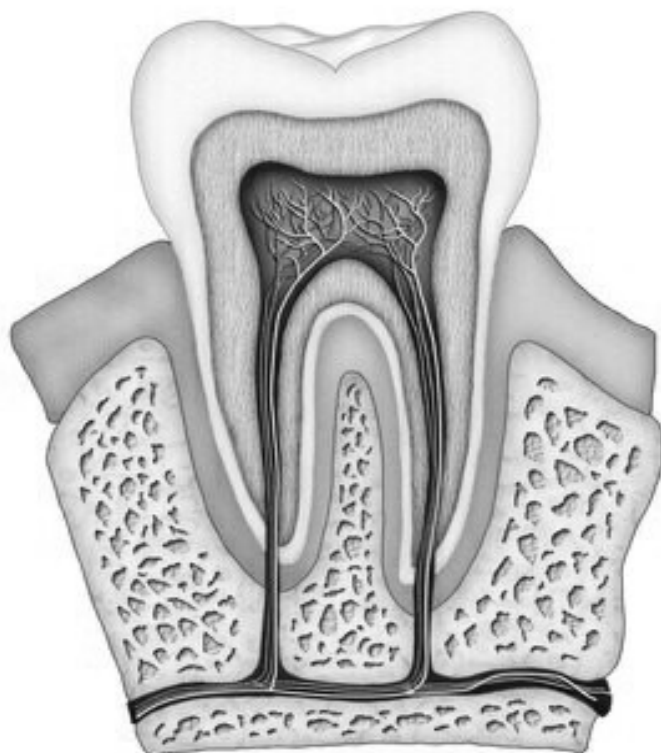

nerw i naczynia krwionośne

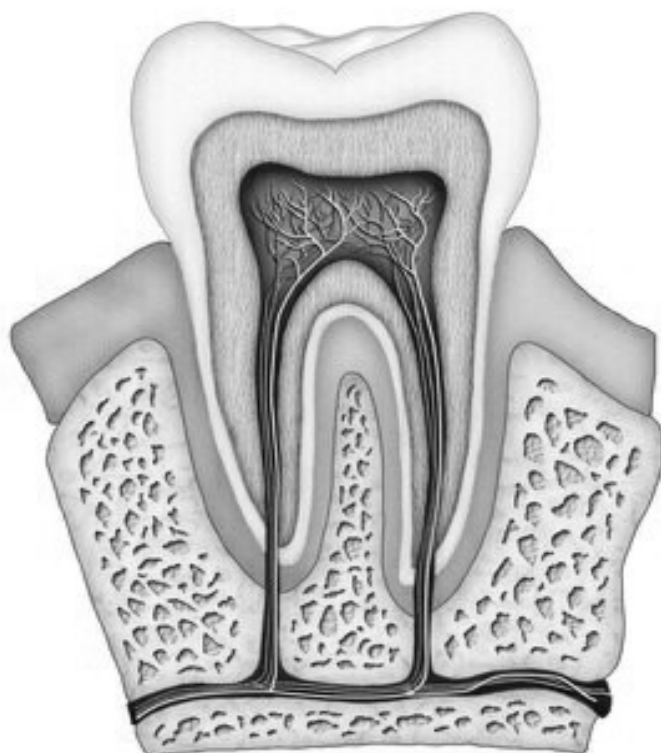

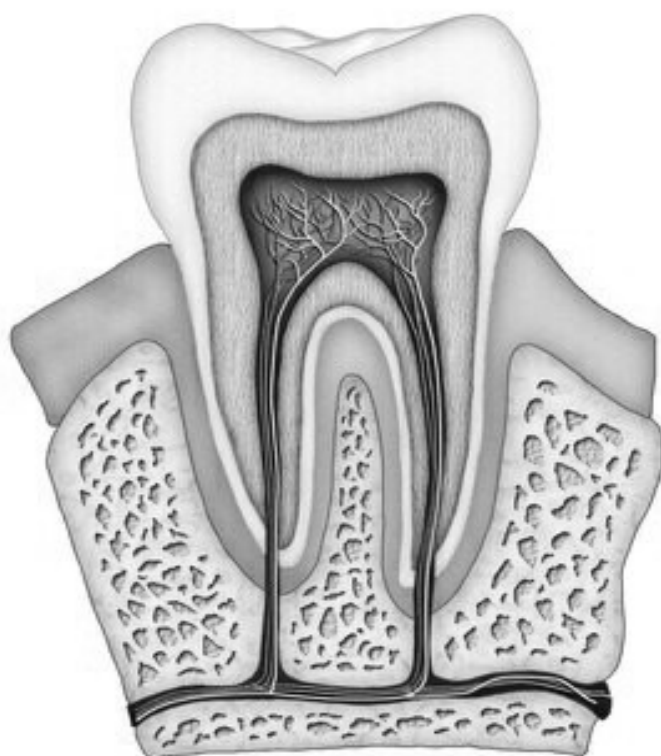

dziąsto

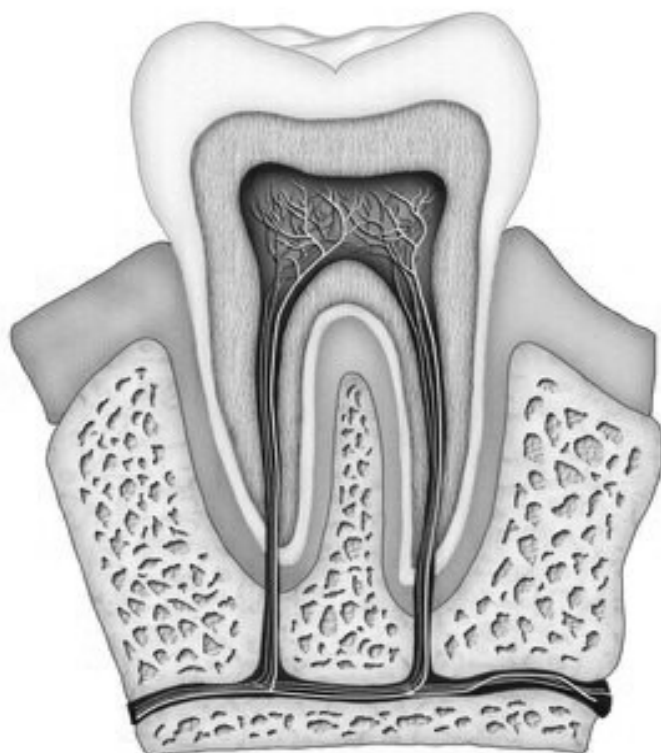

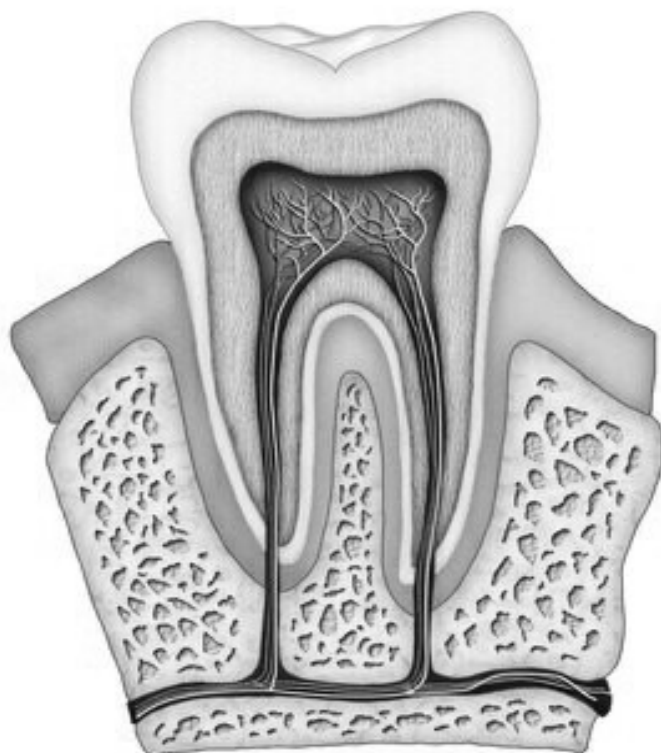

ozębna



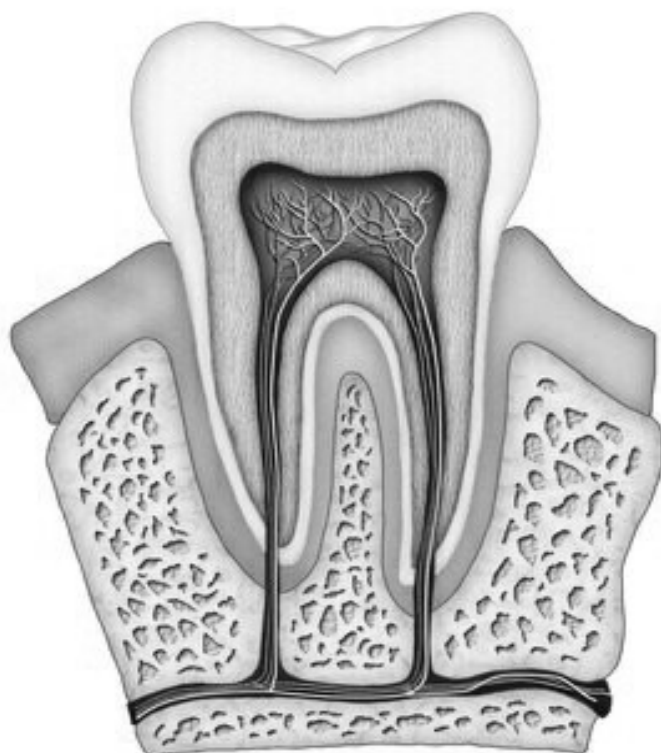

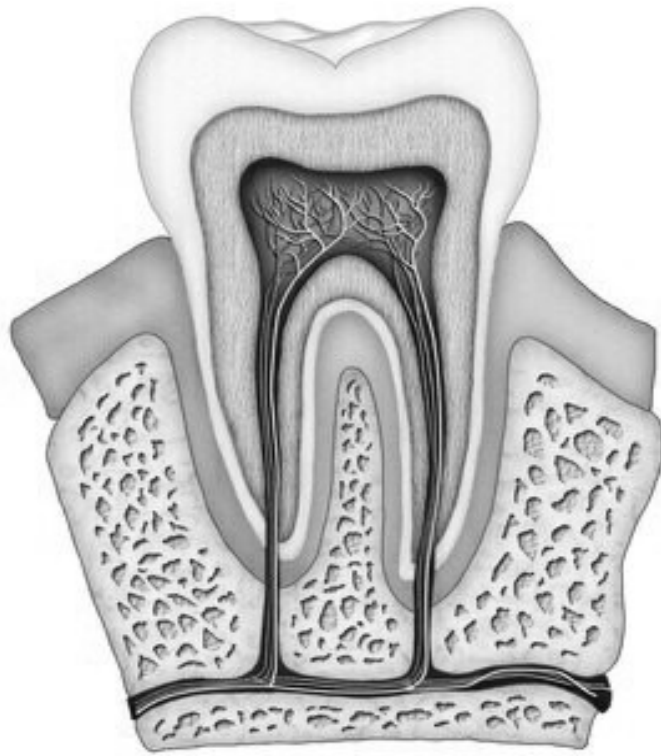

cement



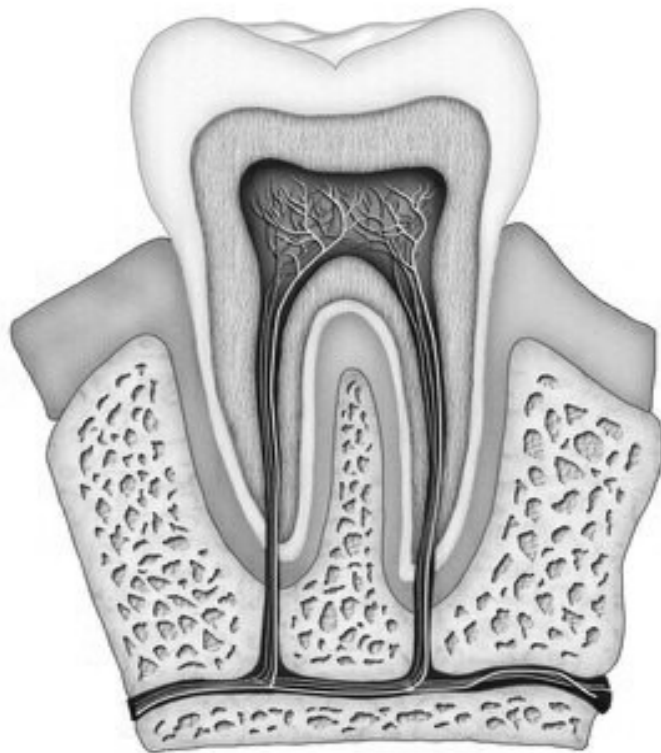



kość







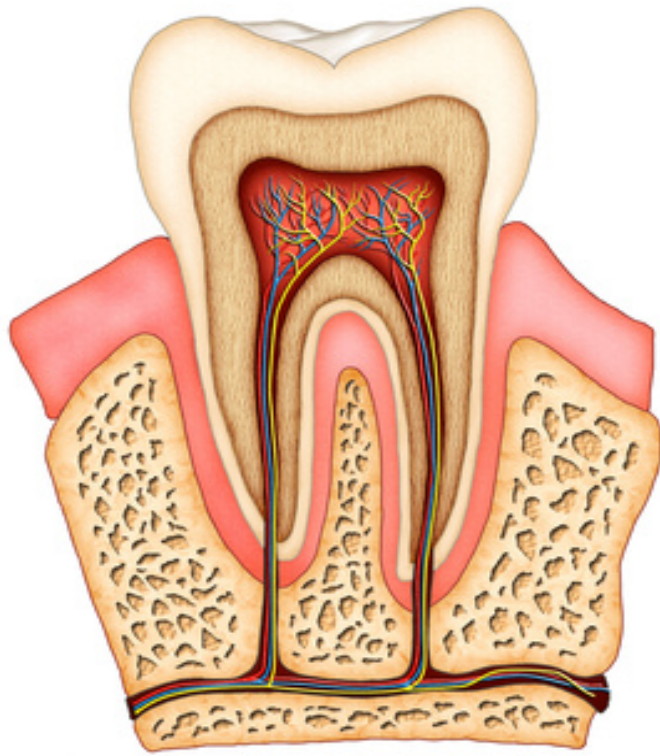

zqb



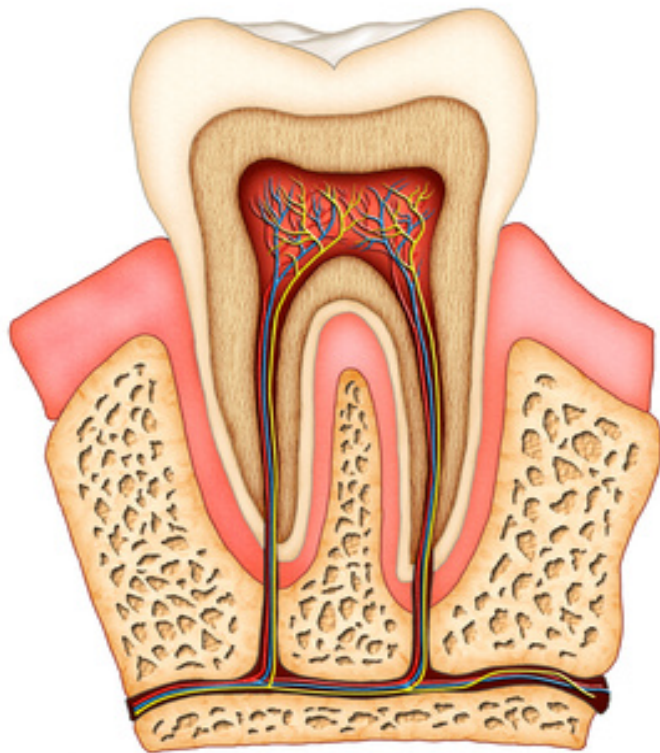

korona

szyjka

korzeń

szkliwo

zębina

miazga

ozębna

dziąsło

cement

kość

ząb

nerw i naczynia krwionośne